



CARDIORISK AAA SCREENING

Patient Name: CAVERT, ANDREA Date: 12-08-2023

DOB: 11/28/1973 Sex: F

Referring Provider: ELIZABETH ANDERSON-HALABUK

Vascular Technician: MICHELE WALTERS

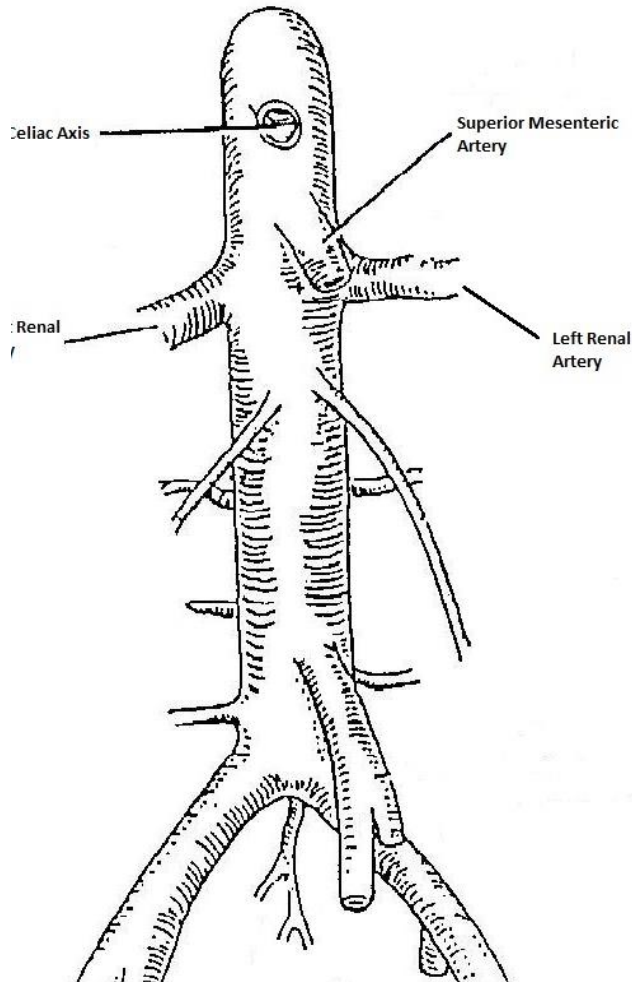

Aorta Prox

1.9 cm Trans X 2.0 cm AP

Aorta Mid

1.8 cm Trans X 1.7 cm AP

Aorta Distal

1.8 cm Trans X 1.8 cm AP

Comments: No Abdominal Aortic Dilatation / Aneurysm was identified in the submitted images. There was no plaque identified in the submitted images.



